stomdevice

Case Study



OSSIX® Volumax

Correction of Buccal Ridge Deficiency at Implant Second Stage Surgery

Dr. Rodrigo Neiva, Gainesville, FL

datumdental

https://stomdevice.ru - стоматологическое и зуботехническое оборудование с доставкой по России и СНГ

stomdevice

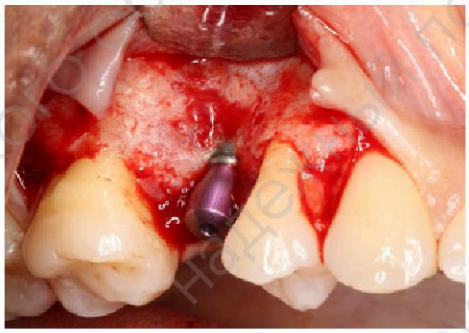
Case background

32 year old female presented with tooth #4 missing. Tooth had been extracted 5 years before initial examinations. A 3.6x13 mm implant was placed in conjunction with GBR to correct horizontal alveolar bone deficiency. At second stage surgery, volumetric soft tissue deficiency and thin buccal plate were found. Soft and hard tissue augmentation were performed using a double-layered OSSIX® Volumax scaffold, without bone grafting materials.

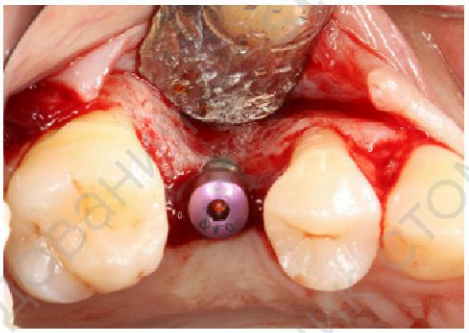
Pre-Op



Occlusal view of #4 implant before surgery to uncover the implant. Soft tissue volume deficiency detected



Flap elevation showing that the buccal plate was thin, but still present



Occlusal view illustrates ridge deficiency that would result in poor esthetic outcome of the future implant restoration

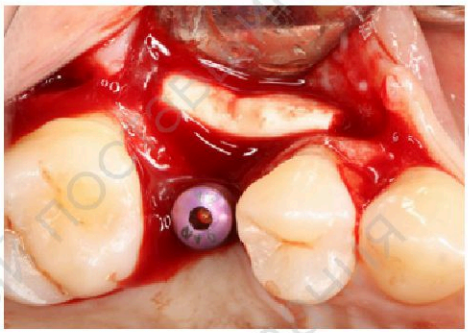
Procedure



OSSIX Volumax (25x30mm) after hydration in sterile saline



OSSIX Volumax folded in half for additional tenting and tissue thickness



OSSIX Volumax adapted for optimal ridge without bone graft



Buccal flag positioned and sutured with 4.0 PTFE sutures



2-week post-op showing optimal wound healing and ridge contours

Please refer to OSSIX Volumax IFU for the full information on indications and contraindications.

https://stomdevice.ru - стоматологическое и зуботехническое оборудование с доставкой по России и СНГ



Provisional restoration was installed at 30 days to develop soft tissue profile

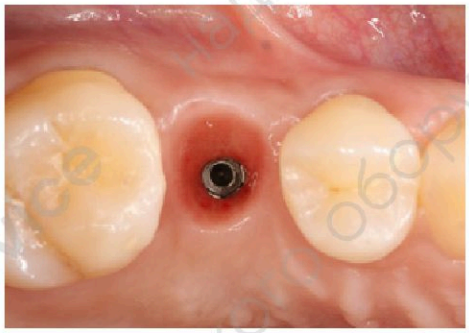


Radiograph at 30 days showing the provisional restoration

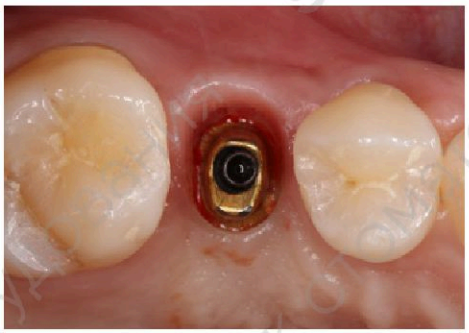
Follow-up – 3 to 5 months



Occlusal view at 3 months before final impressions



Occlusal view at 5 months showing stable results and soft tissue health

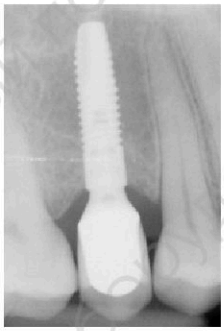


Abutment adaptation to the developed soft tissue profile



Final implant-supported crown – 5 months

Follow-up – 6 months



Radiograph at 6 months showing optimal crestal bone levels



Follow-up at 6 months showing stable results after final restoration



Buccal view showing excellent esthetic result with OSSIX Volumax



6 months CT scan. Original bone and OSSIX Volumax ossification visible

https://stomdevice.ru - стоматологическое и зуботехническое оборудование с доставкой по России и СНГ

stomdevice

Correction of Buccal Ridge Deficiency at Implant Second Stage Surgery

OSSIX® Volumax is a thick, cross-linked, ossifying collagen scaffold, which restores lost volume in guided bone regeneration (GBR) and guided tissue regeneration (GTR) procedures.

OSSIX Volumax is available in 4 sizes.

OSSIX Volumax is currently available in the USA, Europe, Argentina, Canada, Chile, Colombia, Dominican Republic, Hong Kong, India, Israel, Korea, Mexico, and Singapore.

datumdental

www.ossixdental.com

© 2018 Datum Dental, Ltd. All rights reserved. The Datum Dental logo, GLYMATRIX and OSSIX are trademarks and/or registered trademarks of trademarks of Datum Dental Ltd, Datum Biotech Ltd, their subsidiaries, and/or affiliates in the United States and/or other countries. All other company or product names are the trademarks or registered trademarks of their respective holders.

MKT0054-03

https://stomdevice.ru - стоматологическое и зуботехническое оборудование с доставкой по России и СНГ